

A Case Report and Literature review on Oncocytoma of the Parotid Gland

Vishnu M, Haritosh KV, Gabriela CH, Cassandra C*

Department of Otorhinolaryngology, Dr. D Y Patil Medical College, Navi Mumbai, India

*Corresponding author: Cassandra Carvalho, Assistant Professor, Department of Otorhinolaryngology, Dr. D Y Patil Medical College, Navi Mumbai, India, Tel: 9619927772, Email: cassandra.carvalho@dypatil.edu

Received Date: April 8, 2022 Accepted Date: May 20, 2022 Published Date: May 22, 2022

Citation: Vishnu M, Haritosh KV, Gabriela CH, Cassandra C (2022) A Case Report and Literature review on Oncocytoma of the Parotid Gland. J Surg Proce Case Rep 4: 1-6.

Abstract

Oncocytoma, also known as oxyphilic adenoma or mitochondrioma of the parotid gland is a rare benign tumor constituting less than 1.5% of all parotid lesions. As there are no characteristic imaging findings, this lesion often poses a diagnostic and clinical challenge [20]. We report the case of a patient who presented to ENT service with right facial swelling of 6 months duration. Imaging studies USG Neck revealed a fairly well defined heterogeneously hypoechoic lesion with irregular borders is noted involving the parotid gland at the said site of swelling at the infraauricular region shows internal vascularity within? Adenoma. FNAC smears studied from right parotid swelling reveal adequate cellularity against a hemorrhagic background suggestive pleomorphic adenoma – right parotid swelling. Subsequently a biopsy confirmed the presence of Oncocytoma. The patient was treated with total parotidectomy, complete tumor resection and sparing facial nerve surgery. Today the patient is disease free and has no complication

Keywords: Oncocytoma, Parotid Gland

Introduction

Oncocytomas are benign epithelial tumors that most commonly occurs between the sixth through the eighth decade of life with a slightly higher incidence in women. They often present as solitary slow growing painless masses, which are firm, multilobulated and mobile entities upon clinical examination. Computed tomography (CT) and magnetic resonance imaging (MRI) are the image modalities of choice, and on CT, the most common finding is a well-defined homogenous parotid mass. On MRI, these tumors appear hypodense on T1 and T2 sequences. The preferred treatment is complete surgical excision and total parotidectomy in addition, a follow-up MRI at 12 and 24 months is recommended to assess patient progression

Case Presentation

A 77-year-old male presented to ENT service with right facial swelling of 6 months duration. His medical history was unremarkable, he had no pain or cutaneous inflammatory reaction. On examination the swelling was located in the right preauricular and infraauricular region extending upto to the right angle of the mandible. It was firm on palpation, non tender and there was no local rise of temperature. The intra oral examination was unremarkable. A CT and an MRI were performed to identify the nature of the swelling.

CT revealed a well-defined heterogeneously enhancing lesion measuring approximately 2.1 x 2.0x 3.4 (AP x TR x CC) with few non enhancing hypodense areas with is noted involving the superficial lobe right parotid gland with minimal extension into the deep lobe. Posteriorly it is seen abutting and displacing the right sternocleidomastoid muscle with maintained fat planes. No obvious cutaneous defect is noted. No evidence of calcification, fat stranding or adjacent bone involvement is noted.

Right parotid gland is mildly bulky in size and measure 3.7 x 2.1x 5.6cm (APx TR xCC)

Few sub centimeter sized enhancing discrete non necrotic lymph nodes are noted in Ia, bilateral Ib, IIa and IIb levels

Impression: in a known case of pleomorphic adenoma, findings are most likely suggestive of neoplastic etiology with morphology and extension as described above.

USG Neck: a fairly well defined heterogeneously hypoechoic lesion with irregular borders is noted involving the parotid gland at the said site of swelling at the infraauricular region. it shows internal vascularity within.

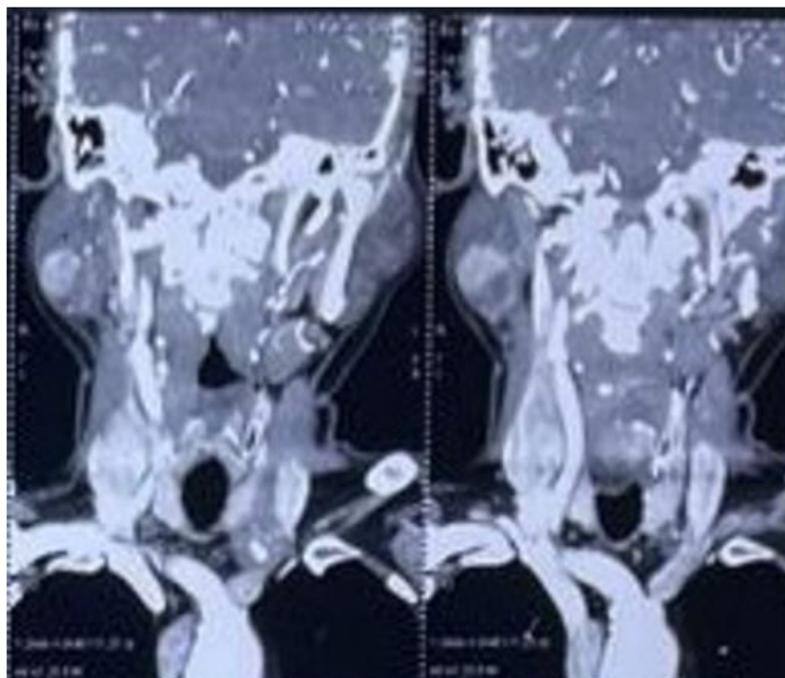

Figure 1: FNAC: FNAC from Right parotid swelling suggestive of pleomorphic adenoma.

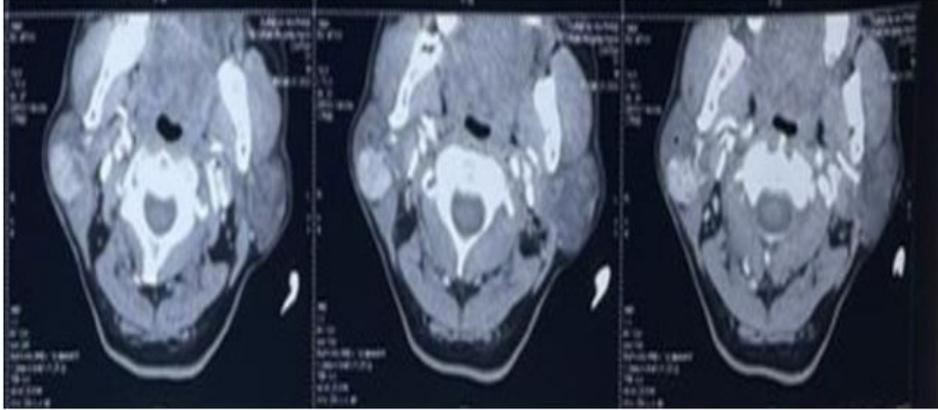

Figure 2: A biopsy was performed on oropharyngeal submucous samples resulting in the following diagnosis: 'fragment of benign epithelial tumor consistent with oncocytoma'

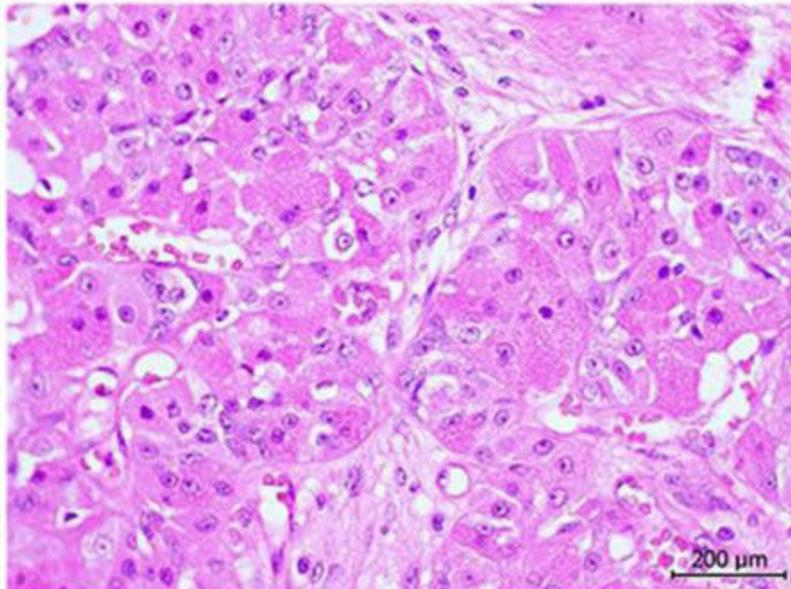

Figure 3: AHE stain.

Following the results of the tests, it was decided that surgical excision was the best treatment with total parotidectomy, complete tumor resection and facial nerve preservation. At present, the patient has remained disease free with no signs of recurrence.

Discussion

Salivary gland tumors account for 3% of head and neck lesions [1] and approximately 80% of these occur in the parotid gland [2]. The majority of parotid gland tumors are located in the superficial lobe and some investigations have reported that 2-4% of parotid tumors originate from the deep lobe. A total of 80-90% of these are benign, mixed tumors and the others are adenoid cystic, mucoepidermoid, acinic cell carcinomas and lipomas [3].

The term 'oncocyte' was first introduced in 1931 by Hamperl [see reference [4]]. Oncocytomas are rare tumors that constitute 0.1-1.5% of salivary gland tumors [4,6,7,8] and only 2.3% of benign epithelial salivary gland neoplasms [5]. Oncocytomas were first described by Jaffe in 1932 [see reference [6]]. The parotid gland is the most commonly involved organ accounting for 78-84% of salivary gland oncocytomas [6]. Oncocytomas are benign epithelial tumors characterized by oncocytes with eosinophilic granular cytoplasm rich in mitochondria [3,4,9]. Oncocytic cells are thought to originate from the transformation of epithelial cells of salivary gland ducts or acini [10]. They occur most commonly in their sixth to eighth decades and are slightly predominant in women [6,11].

This tumor might be seen in other organs such as the nasal and thoracic cavities, ovaries, breast, kidney, thyroid, parathyroid, pituitary, larynx and pancreas [8,9,11].

The clinical presentation of oncocytomas is essentially identical to other benign salivary tumors that present as a solitary slow growing painless mass. They are firm, may be multilobulated and mobile on examination [6,12]. They are classified according to the new World Health Organization (WHO) classification, and histologically there are three distinct types, namely oncocytosis, oncocytoma and oncocytic carcinoma [2].

CT and conventional MRI (using T1- and T2-spin-echo sequences) are presently the image modalities of choice used in the evaluation of both palpable and nonpalpable neck lesions [12]. It is important to decide whether a mass is superficial or deep and if it affects the facial nerve. A frequently used landmark is the retromandibular vein. The facial nerve lies laterally and obliquely to this vein and can be seen on CT and MRI studies. Other considerations for the selection of additional imaging studies include involvement of adjacent tissues, perineural involvement and lymphadenopathy [1].

Technetium-99m pertechnetate scintigraphy (salivary scintigraphy) is useful to evaluate parotid gland masses. There are two ways to explain the mechanism of increasing the uptake of technetium-99m pertechnetate by oncocytoma. There is accumulation in cystic spaces due to the absence of intralobular duct. Another theory is that technetium-99m pertechnetate can concentrate inside the tumor because the cells cannot excrete so much, meaning that the uptake is prolonged [10].

CT has been established as the first-line image modality in the assessment of major salivary gland tumors [6]. Oncocytomas and Warthin's tumors have very similar imaging features; thus, they are indistinguishable in standard CT and MR images [13]. The common CT finding of the parotid oncocytomas described in the literature is a well-defined parotid mass showing homogeneous enhancement. The reports on MRI imaging of parotid oncocytomas describe these tumors as appearing hypodense on both T1 and T2 sequences. This has been attributed to the high cellularity and low water content displaying homogeneous contrast enhancement [3,6-8].

Complete surgical excision with radical or superficial parotidectomy are the treatments of choice [2,6,10]. The extent of the excision is dictated by preoperative clinical and radiolog-

ical (CT, MR) examinations and intraoperative findings [6]. In addition, radiotherapy may play an important role in the management of locally advanced, unresectable, or recurrent salivary gland cancers when surgery is not feasible. Although radiotherapy can be very effective in achieving tumor shrinkage and providing symptomatic relief, curative non-operative approaches have been challenging [14].

The use of systemic chemotherapy in advanced salivary gland cancer has in general been confined to those patients with advanced and incurable disease. Meaningful exploration of this treatment modality has been hampered by the diversity of histologic subtypes and the rarity of the disease. The scientific literature has reported results from clinical trials using a number of different chemotherapeutic agents often found in mixed populations, including patients with different histologic subtypes. Cisplatin-based regimens have been the most frequently explored, but the response rates have been modest, and the impact on survival rate has been impossible to discern.

Perhaps of greater interest in recent years has been the attempt to use our increasing understanding of the biology of these tumors to identify specific molecular targets that might be amenable to molecularly targeted therapies. Although potential molecular targets have been identified, the results using this approach have been disappointing [15-18].

The recurrence rate has been reported to be 20-30% in incomplete excision or multinodularity cases. Malignant differentiation and metastasis are rare [2,10]. A follow-up imaging exam, preferably an MRI at 12 and 24 months after treatment are recommended since most head and neck cancers recur within the first 2 years [19,20].

Conclusion

Oncocytomas are benign epithelial tumors that often occur between the sixth through the eighth decades of life. They present with facial swelling and solid solitary masses upon clinical palpation. Oncocytomas should be assessed using CT and MRI studies to evaluate the extent of their presence. Upon histological verification, a surgical approach should be considered to eradicate the tumor and remove the parotid gland. Follow-up MRI studies are recommended at 12 and 24 months after treatment since most head and neck tumors recur within the first 2 years.

References

1. Day TA, Deveikis J, Gillespie MB, Joe JK, Ogretmen B, Osguthorpe JD, et al (2004) Salivary gland neoplasms. *Curr Treat Options in Oncol* 5: 11-26.
2. Vlachaki E, Tsapas A, Dimitrakopoulos K, Kontzoglou G, Klonizakis I (2009) Parotid gland oncocytoma: a case report. *Cases J* 2: 6423.
3. Özcan C, Talas D, Görür K, Aydın Ö (2006) Incidental deep lobe parotid gland oncocytic neoplasm in an operated larynx cancer patient. *Oral Oncol Extra* 42: 235-240.
5. Yoshihara T, Satoh M, Yamamura Y (1997) An ultra-structural study of oncocytoma and oncocytic carcinoma of the parotid gland. *Med Electron Microsc* 30: 31-36.
6. Sakthikumar KRV, Mohanty S, Dineshkumar K (2007) Solitary oncocytoma of the submandibular salivary gland in an adolescent female: a case report. *Indian J Otolaryngol Head Neck Surg* 59: 171-173.
7. Tan TJ, Tan TY (2010) CT features of parotid gland oncocytomas: a study of 10 cases and literature review. *AJNR Am J Neuroradiol* 31: 1413-1417.
8. Sakai E, Yoda T, Shimamoto H, Hirano Y, Kusama M, Enomoto S (2003) Pathologic and imaging findings of oncocytoma in the deep lobe of the left parotid gland. *Int J Oral Maxillofac Surg* 32: 563-565.
9. Shellenberger TD, Williams MD, Clayman GL, Kumar AJ (2008) Parotid gland oncocytosis: CT findings with histopathologic correlation. *AJNR Am J Neuroradiol* 29: 734-736.
10. Lauro CF, Neuhauser TS, Gill S, Peti J (2012) Radiation-induced oncocytic carcinoma of the parotid in a 66-year-old woman. *J Radiat Oncol* 1: 305-309.
11. Kasai T, Motoori K, Hanazawa T, Nagai Y, Ito H (2007) MR imaging of multinodular bilateral oncocytoma of the parotid gland. *Eur J Radiol Extra* 63: 97-100.
12. Watanabe T, Yoshida Y, Yamamoto O (2011) Oncocytoma of the parotid gland presenting as a subcutaneous tumor. *Eur J Dermatol* 21: 273-274.
13. Srinivasan A, Dvorak R, Perni K, Rohrer S, Mukherji SK (2008) Differentiation of benign and malignant pathology in the head and neck using 3T apparent diffusion coefficient values: early experience. *AJNR Am J Neuroradiol* 29: 40-44.
14. Araki Y, Sakaguchi R (2004) Synchronous oncocytoma and Warthin's tumor in the ipsilateral parotid gland. *Auris Nasus Larynx* 31: 73-78.
15. Armstrong JG, Harrison LB, Thaler HT, et al (1992) The indications for elective treatment of the neck in cancer of the major salivary glands. *Cancer* 69: 615-619.
16. Papaspyrou G, Hoch S, Rinaldo A, et al (2011) Chemotherapy and targeted therapy in adenoid cystic carcinoma of the head and neck: a review. *Head Neck* 33: 905-911.
17. Surakanti SG, Agulnik M (2008) Salivary gland malignancies: the role for chemotherapy and molecular targeted agents. *Semin Oncol* 35: 309-319.
18. Hotte SJ, Winkquist EW, Lamont E, et al. (2005) Imatinib mesylate in patients with adenoid cystic cancers of the salivary glands expressing c-kit: a Princess Margaret Hospital phase II consortium study. *J Clin Oncol* 23: 585-590.
19. Agulnik M, Cohen EW, Cohen RB, et al (2007) Phase II study of Lapatinib in recurrent or metastatic epidermal growth factor receptor and/or erbB2 expressing adenoid cystic carcinoma and non adenoid cystic carcinoma malignant tumors of the salivary glands. *J Clin Oncol* 25: 3978-3984.
20. Gillespie MB, Albergotti WG, Eisele DW (2012) Reurrent salivary gland cancer. *Curr Treat Options Oncol* 13: 58-70.

Submit your manuscript to a JScholar journal and benefit from:

- § Convenient online submission
- § Rigorous peer review
- § Immediate publication on acceptance
- § Open access: articles freely available online
- § High visibility within the field
- § Better discount for your subsequent articles

Submit your manuscript at
<http://www.jscholaronline.org/submit-manuscript.php>